

Immune checkpoint inhibitor treatment and atherosclerotic cardiovascular disease: an emerging clinical problem

Kikkie Poels,¹ Suzanne I.M. Neppelenbroek,^{2,3} Marie José Kersten,³
M. Louisa Antoni,⁴ Esther Lutgens,^{1,5,6} Tom T.P. Seijkens^{1,3,7}

To cite: Poels K, Neppelenbroek S.I.M., Kersten M.J., *et al.* Immune checkpoint inhibitor treatment and atherosclerotic cardiovascular disease: an emerging clinical problem. *Journal for ImmunoTherapy of Cancer* 2021;9:e002916. doi:10.1136/jitc-2021-002916

Accepted 08 June 2021

ABSTRACT

Antibody-mediated blockade of co-inhibitory molecules such as cytotoxic T lymphocyte-associated protein 4, PD1 and PDL1 elicits potent antitumor responses and improves the prognosis of many patients with cancer. As these immune checkpoint inhibitors (ICIs) are increasingly prescribed to a diverse patient population, a broad range of adverse effects is emerging. Atherosclerosis, a lipid-driven chronic inflammatory disease of the large arteries, may be aggravated by ICI treatment. In this review, we discuss recent clinical studies that analyze the correlation between ICI use and atherosclerotic cardiovascular disease (CVD). Indeed, several studies report an increased incidence of atherosclerotic CVD after ICI administration, with the occurrence of pathologies such as myocardial infarction, ischemic stroke and coronary artery disease significantly higher after ICI use. Increased awareness and better monitoring of ICI-treated patients can elucidate risk factors that contribute to ICI-induced aggravation of atherosclerosis and identify promising treatment strategies. For now, optimal cardiovascular risk assessment is required to protect ICI-receiving patients and long-term survivors of cancer from the detrimental effects of ICI therapy on atherosclerotic CVD.

INTRODUCTION

The growing clinical application of immune checkpoint inhibitors (ICIs) both emphasizes the unprecedented beneficial impact of ICIs on the prognosis of patients with cancer and increases our knowledge on the toxicity of these drugs.^{1–3} ICIs that are used in clinical practice include monoclonal antibodies that target the inhibitory immune checkpoint proteins cytotoxic T lymphocyte-associated protein 4 (CTLA4), programmed cell death protein 1 (PD1) and programmed cell death protein ligand 1 (PDL1). Nowadays, ICIs have been approved for more than 50 indications, and the percentage of patients with cancer eligible for ICI treatment increased from 1.54% in 2011 to 43.63% in 2018 and continues to increase rapidly.⁴ Although ICIs were initially approved for patients with metastasized malignancies only, they have become a cornerstone of cancer treatment in

the past decade. Indications have expanded to (neo)adjuvant and maintenance settings, and ICI therapies are increasingly combined with other treatment modalities, such as chemotherapy, radiotherapy and targeted therapies by small molecule inhibitors.^{5–9}

Immune-related adverse events (IRAEs) are a well-known toxicity of ICIs and result from a loss-of-self-tolerance, which triggers acute autoimmune-like inflammatory responses that may affect every organ.³ Severe IRAEs occur in 20%–50% of the ICI-treated patients and clinical manifestations include colitis, dermatitis, thyroiditis, pneumonitis, hepatitis and hypophysitis, and multiorgan involvement is frequently observed.^{3 10 11} Cardiovascular (CV) IRAEs include myocarditis, pericarditis and vasculitis, and account for 0.39%, 0.30% and 0.26% of the IRAEs, respectively.¹² Although relatively rare, ICI-associated myocarditis is a severe complication with a mortality rate of 27.0%–39.7%.^{13 14} These acute CV complications, which most commonly occur within 6 weeks after initiation of ICI therapy, are pathologically characterized by immune cell infiltration in the affected tissue.^{12 15} Interestingly, a recent study by Wei *et al* demonstrated that *Ctla4^{−/−}Pdcd1^{−/−}* mice develop severe myocarditis, which recapitulated ICI-associated myocarditis in humans.¹⁶ Pathological analysis of the myocardium of these mice demonstrated that the large immune cell infiltrates predominantly consisted of cytotoxic T cells and macrophages, suggesting that both lymphoid and myeloid immune cells drive inflammation in ICI-associated myocarditis.¹⁶ Although the majority of acute IRAEs can be overcome by corticosteroid treatment and temporary or permanent discontinuation of ICI therapy, these toxicities may severely compromise the clinical outcome and quality of life of patients with cancer and long-term survivors.^{3 17 18} In addition to these acute IRAEs, ICI therapy



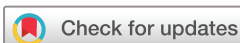

© Author(s) (or their employer(s)) 2021. Re-use permitted under CC BY-NC. No commercial re-use. See rights and permissions. Published by BMJ.

For numbered affiliations see end of article.

Correspondence to

Dr Tom T.P. Seijkens;
t.t.seijkens@amsterdamumc.nl

may also affect the clinical course of pre-existing autoimmune diseases and other more gradually developing inflammatory conditions.^{19–21} For example, 27%–75% of the patients with cancer and a history of rheumatoid arthritis, systemic lupus erythematosus, or inflammatory bowel disease experienced a flare-up on ICI treatment.^{22–24} An important additional concern is the effect of ICIs on atherosclerosis, a chronic lipid-driven inflammatory disease of the larger arteries and a major underlying cause of cardiovascular disease (CVD), including myocardial infarction and ischemic stroke.^{21–25} Subclinical atherosclerosis is common and found in 45%–75% of the patients with cancer.^{26–27} As cancer and atherosclerosis share several risk factors, such as aging, a sedentary lifestyle, smoking and chronic low-grade inflammation, patients with cancer may be more susceptible to develop clinical complications of atherosclerosis, such as myocardial or cerebral infarction.²⁷ Although preclinical studies identified a protective role for the immune checkpoint proteins CTLA4, PD1 and PDL1 in experimental atherosclerosis, clinical data on the effects of ICI-mediated inhibition of these proteins on atherosclerotic CVD were sparse. However, recently, several clinical studies have provided a new perspective on the effects of ICI therapy on atherosclerosis.^{27–31}

Here we discuss the effects of ICI therapy on atherosclerosis in patients with cancer and explore the pathophysiology of ICI-related atherosclerotic CVD. Furthermore, we discuss potential strategies to reduce the impact of atherosclerotic CVD on ICI-treated patients with cancer.

ICI THERAPY IS ASSOCIATED WITH ATHEROSCLEROTIC CV EVENTS

Until recently, clinical studies on the effect of ICIs on atherosclerosis were mainly limited to case reports and smaller cohort studies.^{27–29–32} In a larger study, Bar *et al* retrospectively analyzed the incidence of acute vascular complications among 1215 patients with cancer who received ICI therapy.³⁰ Approximately 1% of the patients developed a myocardial infarction or ischemic stroke within 6 months after initiation of ICI treatment.³⁰ Additionally, a recently published systematic review analyzed the incidence of arterial thrombotic events, in particular stroke and myocardial infarction, following ICI therapy.³³ Among 17 studies, with a total of 10,106 subjects, the incidence rate of arterial thrombotic events in ICI-treated patients was 1.1%.³³ The risk was independent of single or combination ICI treatment, but did seem associated with some cancer types with high thrombogenic properties, such as pancreatic and advanced genitourinary cancer.^{33–34} Despite the high level of evidence a systematic review offers, determining the proportion of arterial thrombotic event attributable to ICIs alone remains complex thus far. The included retrospective studies might have suffered from selection bias, and prospective studies had a short follow-up and limited external validity due to their selection criteria. Information on

concomitant or previous use of glucocorticoids, chemotherapy and radiotherapy is often not reported. These limitations hamper the translation of these retrospective data to everyday clinical practice.

A recent publication of Drobni *et al* provides more detailed insights into the association between ICI therapy and atherosclerotic CVD in patients with cancer.³¹ This study investigated the incidence of atherosclerotic CV events, defined as a composite of myocardial infarction, coronary revascularization, and ischemic stroke, in a cohort of 2842 patients with cancer, with a median age of 64 years who underwent ICI therapy and a control group of patients with cancer who did not undergo ICI treatment.³¹ Non-small cell lung cancer (NSCLC) and melanoma were the most common cancer types in the ICI-treated cohort and the majority of patients (75.3%) was treated with PD1 inhibitors, with a median treatment duration of five cycles. Although the control group was matched for age, CV history, and cancer type, the presence of classical CV risk factors, including hypertension, hyperlipidemia and diabetes mellitus, was more common in the control group.³¹ Accordingly, the use of angiotensin receptor blockers, ACE inhibitors, β -blockers, aspirin, other antiplatelet therapies, and non-statin dyslipidemia therapies was higher in the control group. In this large cohort study, ICI therapy was associated with a 4.7-fold increase in atherosclerotic CV events (5.35 events/100 person years in ICI patients vs 1.02 events/100 person years in controls).³¹ For the individual secondary outcomes of myocardial infarction, coronary revascularization and ischemic stroke, hazard ratios were 7.2, 3.0, and 4.6, respectively.³¹ A limitation of this approach is the potential detection bias that may have occurred due to closer (CV) monitoring of patients following ICI therapy in comparison to the patients who did not receive ICI treatment. The results from the matched cohort study were confirmed with a case-crossover design among the same 2842 patients who started ICI therapy. During a 2-year follow-up period, 119 individuals developed a CV event, as compared with 66 patients in the 2-year period prior to initiation of ICI treatment, resulting in a 4.8-fold increase in CV events, which confirmed the findings of the case-control study.³¹ Subgroup analysis of the case-control study demonstrated that sex, age, Body Mass Index (BMI), a history of CV events, diabetes, and cancer type had no significant impact on the incidence of atherosclerotic CVD.³¹

As atherosclerosis is a pathological process that develops gradually, it may take years or even decades before its clinical complications become manifest. Long-term follow-up studies and registries of ICI-treated patients with cancer, as well as long-term survivors of cancer are therefore required. Nevertheless, the current data demonstrate that ICI therapy is associated with an increased risk of atherosclerotic CVD, even during a limited follow-up period. Importantly, the risk of ICI-related CV complications has so far been reported to be independent of the presence of most classical CV risk factors, such as age, BMI and

diabetes, which suggests that other pathophysiological factors drive the development of ICI-related atherosclerotic CV events.

INSIGHTS FROM IMAGING STUDIES: ICI THERAPY INCREASES VASCULAR INFLAMMATION AND PLAQUE PROGRESSION

Low-grade inflammation of the arterial wall has a critical role in the formation of atherosclerotic lesions and the subsequent development of clinical complications.³² Previous studies demonstrated that 2-(¹⁸F)fluorodeoxyglucose (FDG) positron emission tomography (PET)/CT is a valid strategy to evaluate atherosclerosis-associated inflammation in the arterial wall.³⁵ As ¹⁸F-FDG PET/CT is routinely applied to diagnose malignancies and evaluate therapeutic responses, this imaging modality also provides the opportunity to evaluate the effects of ICI therapy on vascular inflammation in patients with cancer. We previously investigated the effects of short-term ICI therapy on vascular inflammation in a small cohort of 10 ICI-treated patients with melanoma with a mean age of 53 years and without a history of CVD.³⁶ The majority of patients was treated with ipilimumab (intratumoral or intravenously) and nivolumab (intravenously), one patient received pembrolizumab (intravenously). FDG uptake was measured in the thoracic aorta and carotid arteries before and 6 weeks after initiation of ICI treatment. No differences in arterial FDG maximum standardized uptake values (SUV_{max}) were observed, indicating that short-term ICI treatment did not affect vascular inflammation in this small cohort of patients with melanoma.³⁶ Another recent study investigated the effects of ICIs on vascular inflammation in a group of 20 patients with melanoma, a mean age of 74 years, and unknown history of CVD, who were treated for a longer period.³⁷ In this study, in which 80% of the patients received PD1 inhibitors, 5% received CTLA4 inhibitors, and 15% received dual therapy with PD1 and CTLA4 inhibitors, FDG uptake was measured in six arterial regions (ascending aorta, aortic arch, descending aorta, abdominal aorta, and both iliac arteries) before and 4.4 months after initiation of ICI treatment.³⁷ ICI therapy significantly increased FDG uptake in all arterial regions, as reflected by a 22.1% increase in FDG SUV_{max} after the start of ICI treatment.³⁷ Interestingly, the increase of SUV_{max} values was most prominent in non-calcified and mildly calcified arterial segments, whereas FDG uptake in the moderately–severely calcified arterial wall was unaffected by ICI therapy.³⁷ These important findings suggest that ICI therapy aggravates inflammation particularly in more initial, non-calcified and mildly calcified atherosclerotic lesions and not in advanced calcified lesions. This corresponds with the histological characteristics of initial atherosclerotic plaques, which have a relatively high abundance of inflammatory cells, whereas advanced lesions contain larger necrotic, calcified and fibrotic regions and relatively lower numbers of immune cells.^{38,39} Importantly, these results imply that ICI therapy may accelerate the progression of initial atherosclerotic

lesions towards more advanced, clinically unfavorable plaques by increasing vascular inflammation.

In a different approach which used conventional CT imaging to assess the effect of ICIs on thoracic atherosclerotic plaque burden, Drobni *et al* demonstrated that the progression rate of both total and non-calcified plaque volume increased after ICI therapy.³¹ Thoracic plaque volume increased from 2.1%/year before ICI treatment to 6.7%/year following the initiation of ICI therapy. Interestingly, the ICI-associated increase in total plaque burden was significantly lower in patients with cancer who used statins, as compared with patients who did not use these agents, suggesting that statins may reduce the ICI-related increase in plaque progression, which may have important clinical consequences, as discussed further.³¹ In contrast to these findings, partial resolution of large, but uncalcified, atherosclerotic lesions following anti-PD(L) one treatment has been described in a case report and a small cohort study.^{40,41} Unfortunately, the reports did not include PET-CT imaging, which would have improved the interpretation of these interesting observations.

In addition to local vascular inflammation, atherosclerotic disease is also characterized by a systemic inflammatory response, reflected by increased hematopoietic activity and elevated levels of the inflammatory biomarker C reactive protein (CRP).^{42,43} Consistent with previous studies, we recently demonstrated that ICIs did not affect FDG uptake in the spleen and vertebral bone marrow of patients with cancer, indicating that hematopoietic activity was unaffected by ICI therapy.^{36,37} Moreover, plasma CRP levels were not affected by ICI treatment.³⁷ Although these data suggest that short-term ICI therapy does not have a major impact on the atherosclerosis-associated systemic inflammatory response in patients with cancer, more detailed analyses of the number and activation status of circulating immune cells, such as monocytes and T cells, and inflammatory mediators, such as interleukin (IL)-1 β and IL-6, will be required to address this important point.

Together these imaging studies demonstrate that ICI therapy not only triggers low-grade inflammation of the arterial wall but also increases the progression rate of atherosclerosis in ICI-treated patients, which may contribute to increased occurrence of acute CV events in these patients.

PATHOPHYSIOLOGY OF ICI-RELATED ATHEROSCLEROTIC CVD

ICIs release the natural brake on T-cell activation, which enhances T cell-mediated antitumor responses.³ Besides these on-target effects, ICI-induced T-cell activation may also elicit off-tumor immune responses that result in acute IRAEs, flare-ups of pre-existing autoimmune diseases, or aggravation of more gradually developing inflammatory conditions, such as atherosclerosis.^{3,19–21} Mass cytometry and single-cell RNA sequencing of atherosclerotic lesions recently identified T cells as a dominant immune cell type in both human and murine atherosclerotic lesions.^{44–46} The phenotypical spectrum of CD4⁺ and CD8⁺ T cells in

Table 1 Overview of in vivo experiments determining the role of CTLA4, PD1 and PDL1/2 in atherosclerosis

Study	Model	Atherosclerosis	Effect on plaque	Effect on immune cells
Bu <i>et al</i> ⁴⁹	<i>Pd1</i> ^{-/-} <i>Ldlr</i> ^{-/-} mice	↑	↑ Lesion size ↑ CD4 ⁺ T cells ↑ CD8 ⁺ T cells ↑ Macrophages ↑ Apoptotic cells	↑ IFN-γ and TNF-α in splenic T cells
Bu <i>et al</i> ⁴⁹	Antibody-mediated PD1 inhibition in <i>Ldlr</i> ^{-/-} mice	↑	=Lesion size ↑ CD4 ⁺ T cells ↑ CD8 ⁺ T cells	↑ IFN-producing splenic T cells ↑ Lymph node size ↑ Lymph node CD4 ⁺ CD8 ⁺ T cells
Ewing <i>et al</i> ⁵¹	Abatacept in femoral arterial cuff ApoE3 ⁺ Leiden mice	↓	↓ Intimal thickening ↓ Lumenostenosis ↓ Intimal leukocytes	↓ Systemic CD4 ⁺ T-cell activation ↓ Splenic regulatory T cells ↓ Plasma IFN-γ
Ewing <i>et al</i> ⁵¹	Anti-CTLA4 antibody in femoral arterial cuff ApoE3 ⁺ Leiden mice	↑	↑ Intimal thickening ↑ Lumenostenosis =intimal leukocytes	n/a
Gotsman <i>et al</i> ⁴⁸	<i>Pdl1/2</i> ^{-/-} <i>Ldlr</i> ^{-/-} mice	↑	↑ Lesion size ↑ CD4 ⁺ T cells ↑ CD8 ⁺ T cells ↑ Macrophages	↑ Total cells in spleen and lymph node ↑ CD4 ⁺ proliferation
Matsumoto <i>et al</i> ⁵²	T cell-specific constitutive CTLA4 expression <i>ApoE</i> ^{-/-} mice	↓	↓ Lesion size ↓ CD4 ⁺ T cells ↓ Macrophages	↓ Splenic CD4 ⁺ proliferation
Poels <i>et al</i> ⁵³	Anti-CTLA4 antibody in <i>Ldlr</i> ^{-/-} mice	↑	↑ Lesion size ↑ Advanced lesions ↑ Necrotic core ↑ CD3 ⁺ T cells	↓ Naïve T cells in spleen and circulation ↑ Effector memory T cells in spleen and circulation
Poels <i>et al</i> ³⁶	Combined anti-CTLA4 and anti-PD1 antibodies in <i>Ldlr</i> ^{-/-} mice	↑	↑ Advanced lesions ↑ Necrotic core ↑ Apoptotic macrophages ↑ CD3 ⁺ T cells ↑ CD8 ⁺ T cells	↓ Naïve T cells in spleen and circulation ↑ Effector memory T cells in spleen and circulation ↑ Splenic regulatory T cells

↑ indicates an increase in atherosclerotic burden; ↓ indicates a decrease in atherosclerotic burden.

CTLA4, cytotoxic T lymphocyte-associated protein 4; IFN-γ, interferon gamma; PD1, programmed cell death protein 1; PDL1, programmed cell death protein ligand 1.

the plaque ranged from a fully activated status, characterized by the expression of inflammatory effector molecules, such as granzymes and cytokines, to a more quiescent and exhausted phenotype.^{44–46} Exhausted T cells are, among other markers, characterized by high PD1 expression, indicating that antibody-mediated blockade of PD1 could reactivate these exhausted cells.⁴⁶ Given their abundant presence and heterogenic phenotype in the atherosclerotic plaque, T cells not only drive the progression of atherosclerosis towards more advanced, clinically unfavorable lesions but also directly contribute to plaque rupture and the subsequent development of acute CV events.^{21 25 44 45 47} Consequently, ICI-mediated activation of T cells may have a major impact on atherogenesis.

Genetic knockout models and pharmacological modulation of the ICI-target proteins PD1, PDL1, and CTLA4 have been used to explore the role of these co-inhibitory

proteins in experimental atherosclerosis (table 1).³² Genetic deficiency of PD1, PDL1/2 or antibody-mediated inhibition of PD1 aggravated atherosclerotic burden in hyperlipidemic *Ldlr*^{-/-} mice and induced an inflammatory plaque phenotype characterized by an increased abundance of both CD4⁺ and CD8⁺ T cells and macrophages.^{48 49} *Pdl1/2*^{-/-} *Ldlr*^{-/-} T cells were more susceptible to antigen-presenting cell-induced proliferation, had an activated phenotype, characterized by high CD25 and low CD62L expression, and expressed higher levels of the proatherosclerotic cytokines interferon gamma and tumor necrosis factor alpha.^{48 49} Together these findings demonstrate that deficiency of the PD1-PDL1 dyad triggers an activated T-cell phenotype that drives atherogenesis. A comparable atheroprotective role has been attributed to CTLA4. Both T cell-specific overexpression of CTLA4 or treatment with the CTLA4-Ig fusion protein

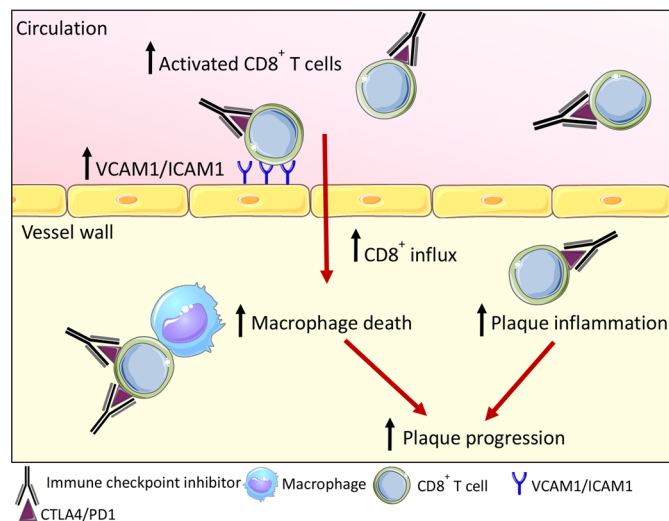

Figure 1 Effects of antibody-mediated blockade of CTLA4 and PD1 in *Ldlr*^{-/-} mice. Immune checkpoint inhibitors inhibit CTLA4 and PD1 signaling and thereby promote activation of both splenic and circulating CD8⁺ T cells. Endothelial activation markers VCAM1 and ICAM1 are upregulated and facilitate the influx of CD8⁺ T cells into the vessel wall. Once they have entered the lesion, CD8⁺ T cells induce macrophage death and increase the T-cell:macrophage ratio, thus driving lymphoid-driven plaque inflammation. Together, this promotes plaque progression. CTLA4, cytotoxic T lymphocyte-associated protein 4; PD1, programmed cell death protein 1.

abatacept reduced atherosclerosis in hyperlipidemic mice, whereas antibody-mediated inhibition of CTLA4 increased atherosclerotic burden in *Ldlr*^{-/-} mice.^{50–53} Blockage of CTLA4 induced an activated CD4⁺ and CD8⁺ T-cell profile in the circulation and lymphoid organs and promoted activation of the aortic endothelium.⁵³ Atherosclerotic lesion size increased on CTLA4 inhibition and plaques contained more T cells, which promoted necrotic core formation and subsequent plaque progression towards an advanced, clinically unfavorable phenotype.⁵³ As combined inhibition of CTLA4 and PD1 is a therapeutic strategy for several malignancies, we recently investigated the effects of dual antibody-mediated inhibition of CTLA4 and PD1 on atherosclerosis in *Ldlr*^{-/-} mice.³⁶

Short-term (5 weeks) antibody treatment did not affect atherosclerotic lesion size. However, morphological analysis of the plaque phenotype demonstrated that inhibition of CTLA4 and PD1 resulted in a more advanced, clinically unfavorable plaque phenotype.³⁶ Antibody treatment also induced endothelial activation, characterized by increased expression of adhesion molecules, including VCAM1 and ICAM1, which may enhance immune cell migration into the plaque.³⁶ Accordingly, CD8⁺ T-cell abundance in the plaque increased by 2.7-fold, which increased the T cell:macrophage ratio (figure 1).³⁶ Interestingly, a comparable T cell-driven inflammatory response was observed in coronary atherosclerotic lesions of 11 ICI-treated patients with cancer who died from non-CV causes.⁵⁴ Together these data highlight

an atheroprotective role for PD1, PDL1 and CTLA4 in atherosclerosis and suggest that ICI-mediated inhibition of these proteins induces a predominantly T cell-driven inflammatory response in atherosclerotic plaques, which promotes lesion formation and progression towards clinically unfavorable plaque phenotypes.

While the molecular pathways of ICI-associated atherosclerosis are incompletely understood, Luoma *et al* demonstrated that ICI-related colitis, a common and more acute ICI-associated IRAE, was associated with striking changes in CD8⁺ and CD4⁺ T-cell populations in the colon, characterized by a shift from a tissue-resident memory phenotype to a proliferating, inflammatory effector cell profile.⁵⁵ Additional alterations were also detected in regulatory T-cell populations.⁵⁵ Although regulatory T-cell numbers in the colon were increased in ICI-treated patients with colitis, a cluster of regulatory T cells that expressed inflammatory genes, such as *IL12RB2*, *CXCR3* and *STAT1*, was enriched in patients with colitis, suggesting that the regulatory function of these cells was compromised.⁵⁵ Myeloid cells that expressed high levels of cytokines, such as tumour necrosis factor, IL-1 β and oncostatin M (OSM), and chemokines (eg, CXCL9 and CXCL10) were also enriched in biopsies from ICI-treated patients with colitis.⁵⁵ Together these data show that ICI-induced colon inflammation results from a complex multidimensional inflammatory network that involves the activation, proliferation and recruitment of effector T cells, potential suppression of regulatory T-cell function, as well as the activation of myeloid cells.⁵⁵ Whether a comparable inflammatory program also drives more gradually developing ICI-related complications, such as atherosclerotic CVD, should be investigated in future studies.

ROLE OF CONVENTIONAL CV RISK STRATIFICATION IN ICI-ASSOCIATED ATHEROSCLEROTIC CVD

Besides an etiological approach to elucidate the pathophysiological pathways that drive ICI-associated atherosclerotic CVD, predictive research is warranted for risk stratification and possible prevention of CV events. Increasing the awareness of ICI-associated atherosclerotic CVD among clinicians is an important first step to prevent these adverse events. However, further risk stratification is required to identify those individuals that may benefit most from preventive measures. Conflicting data have been reported on the role of traditional CV risk factors in the development of ICI-associated atherosclerotic CV events. For example, a retrospective single-center study among 1215 patients with cancer found that the presence of hypertension, dyslipidemia or a history of CVD increased the risk of novel CV events following the initiation of ICI therapy.³⁰ Accordingly, the presence of subclinical atherosclerosis (eg, severe coronary calcification or severe aortic calcification) on routinely obtained chest and abdominal CT scans prior to ICI therapy was also associated with ICI-related CV events.⁵⁶ In contrast, Drobni and colleagues

found no significant associations between ICI-associated CV events and sex, age, the presence of type 2 diabetes mellitus or a history of CVD in a cohort of 2842 patients with cancer with matched controls.³¹ Similar findings were reported by Schiffer *et al*, who recently analyzed CV events among 76 ICI-treated patients who were referred to a cardio-oncology clinic.⁵⁶ During a median follow-up of 11 months, 80 non-ischemic and ischemic CV events were observed among 49 patients and the median time to an event was 97 days after the start of ICI therapy.⁵⁶ In this small cohort, previous CVD and the presence of conventional CV risk factors, including smoking, hypertension, type 2 diabetes mellitus and hyperlipidemia, were not associated with the occurrence of CV complications.⁵⁶ The somewhat unexpected finding of no association between traditional risk factors and CV events in these studies might indicate that there is a risk of bias. To draw the correct inferences, future studies should focus on preventing possible mechanisms of bias that might occur in retrospective studies. Confounding by indication might have occurred because the underlying probability to be prescribed with an ICI (metastatic disease) can also be associated with CVD or because cardioprotective medication associated with being hypertensive (blood pressure medication and/or statins) interacts with ICI, resulting in a lower risk of CV disease (and thereby leading to a less strong association between traditional risk factors and the outcome). Matching is part of the solution but might lead to selection bias. In future studies, competing risk analysis and propensity score matching could be solutions to address confounding and selection in retrospective studies, since the risk of being exposed or not is taken into account, based on patient and treatment variables. Future studies should preferably be prospective cohort studies with detailed information on prior treatment (chemotherapy and radiotherapy), concomitant therapy (glucocorticoids and cardioprotective medication), and with a long follow-up time and clear selection criteria, to address internal and external validity issues.

Risk stratification beyond traditional risk factors can be assessed with non-invasive vascular measurements. For example, the carotid intima-media thickness test relies on the ultrasonic measurement of the thickness between the two inner layers of the blood vessel, caused by intimal hyperplasia in atherosclerosis.⁵⁷ Additionally, the pulse wave velocity (PWV) assesses arterial stiffness by measuring the rate at which a blood pressure wave propagates through the artery.⁵⁸ Both tests are independent risk markers for atherosclerotic disease and especially the PWV has emerged as a useful tool for diagnosis and risk stratification as it offers incremental information in the prediction for future CVD.^{57–59} Additionally, a recent study used CT scans to determine calcification levels in the coronary arteries (right, left main, left anterior and left circumflex) of ICI-treated patients and found a positive correlation between baseline coronary calcification and CV events after ICI use ($p=0.018$).⁵⁶ Even though no atherosclerotic CVD cases were reported in this small

cohort ($n=76$),⁵⁶ a similar imaging strategy could be used to identify whether risk of aggravated atherosclerosis can be predicted with baseline CT scans.

Together these studies suggest that additional CV risk stratification strategies may be required to identify the individuals who are at risk of developing CVD following ICI therapy. Whether circulating inflammatory biomarkers, such as CRP, the presence of low-grade vascular inflammation detected on routinely obtained imaging studies, including ¹⁸F-FDG PET/CT, or the assessment of subclinical atherosclerosis improves CV risk stratification should be determined in large and long-term follow-up studies of ICI-treated patients with cancer and long-term survivors. These markers need to be further validated in prospective cohorts and risk prediction studies can assess the incremental value that these novel markers offer in risk stratification beyond traditional risk factors.

POTENTIAL PREVENTIVE PHARMACOLOGICAL STRATEGIES

Hydroxymethylglutaryl-CoA (HMG-CoA) reductase inhibitors, also known as statins, are a well-characterized and broadly applied therapy for dyslipidemia. Interestingly, the concomitant use of statins reduced the annual increase in total atherosclerotic burden among ICI-treated patients with cancer by ~37%.³¹ The statin-associated reduction was even more pronounced in non-calcified atherosclerotic lesions, indicating that statins may halt the progression of initial atherosclerotic lesions towards clinically unfavorable calcified lesions in these subjects.³¹ These observations are in accordance with previous observations in patients without cancer, in which statins reduced both systemic and local inflammation in the atherosclerotic plaque, thereby improving the stability of these lesions.^{60,61} Whether statins have similar beneficial effects in patients without dyslipidemia is currently unknown. Although it is suggested that HMG-CoA reductase inhibitors have the potential to halt the progression of atherosclerosis in ICI-treated patients, large prospective clinical studies are undoubtedly required to further evaluate the efficacy and safety of statins in this context.³¹ Similar to statins, the concomitant short-term use of corticosteroids was also associated with a reduced incidence of ICI-associated CVD among patients with cancer.³¹ However, the adverse effects of these anti-inflammatory drugs, as well as the potential negative effects on ICI efficacy, limit the clinical applicability of corticosteroids as preventive pharmacological intervention in ICI-treated patients with cancer who are at risk of atherosclerotic CVD.

Given the central role of low-grade, subclinical inflammation in atherogenesis, several recent clinical studies evaluated the efficacy of anti-inflammatory interventions on (recurrent) atherosclerotic CVD. For example, low-dose colchicine, an anti-inflammatory drug currently registered for the treatment of gout, familial Mediterranean fever, and pericarditis, reduced ischemic CV events in patients with coronary artery disease.⁶²

Moreover, colchicine reduced recurrent ischemic CV events in patients with a recent myocardial infarction.⁶³ Whether colchicine has the potential to reduce ICI-associated atherosclerosis is currently unknown, but it has been reported that colchicine prevented recurrent ICI-associated inflammatory arthritis in a patient who received the PD1 inhibitor nivolumab for renal cell carcinoma.⁶⁴ The well-known and favorable safety profile, oral availability and inexpensiveness may further increase the clinical applicability of this drug.

CV DRUGS TO BOOST ICI EFFICACY?

Several recent studies suggest a possible interaction between conventional CV drugs and the efficacy of ICIs. In a retrospective observational study, Cortellini *et al* assessed the impact of the concomitant use of several frequently prescribed drugs for CVD on clinical outcome of 1012 anti-PD(L)1-treated patients with cancer, in particular NSCLC, melanoma and renal cell carcinoma.⁶⁵ After a median follow-up of 24.2 months, it was found that the use of either β -blockers (HR 1.76, 95% CI 1.16 to 2.69), statins (HR 1.60, 95% CI 1.14 to 2.25) and aspirin (HR 1.47, 95% CI 1.04 to 2.08) was associated with an increased response rate to ICI therapy.⁶⁵ Although additional studies are required to confirm these observational data, previous (pre)clinical studies also showed that conventional CV drugs may affect ICI efficacy.^{66–68} For example, the non-selective β -blocker propranolol increased progression-free survival in patients with stage IB–IIIA melanoma in a small prospective study.⁶⁶ In a murine melanoma model, both non-selective β -blockers and selective beta-2 adrenergic antagonists improved antitumor immunity following PD1 inhibition, potentially by enhancing both T-cell and myeloid effector functions.⁶⁷ Statin treatment also improved the efficacy of PD1 targeted therapies in murine cancer models.⁶⁹ Moreover, cholesterol has been shown to compromise antitumor activity of cytotoxic T cells by increasing ER stress and inducing the expression of co-inhibitory molecules, such as PD1, LAG3 and TIM3.^{70–71} Accordingly, reduction of cholesterol restored the antitumor activity of these cells.^{70–71} Recently, it was also demonstrated that antibody-mediated inhibition of the enzyme proprotein convertase subtilisin/kexin type 9, which is a recently implemented therapy for dyslipidemia, augments the efficacy of ICI therapy in murine melanoma models by increasing the expression of MHC class I on tumor cells, which increased the immunogenicity of the tumor.⁶⁸ These clinical and preclinical observations, in conjunction with many other studies, suggest that conventional CV drugs may enhance the efficacy of ICI treatment. This important concept warrants further investigation, especially as these CV drugs are readily available, have known safety profiles and could therefore be rapidly implemented as additive strategy to boost ICI efficacy.

CONCLUSIONS AND FUTURE PERSPECTIVE

In this review, we discussed recently published studies demonstrating increased incidence of atherosclerotic CVD in ICI-treated patients. As ICIs are being increasingly prescribed, the number of patients with ICI-associated atherosclerotic CVD is expected to rise in the coming years. Therefore, it is of vital importance to unravel the mechanisms that drive ICI-induced alterations in atherosclerosis. Additionally, the use of conventional CV drugs to counteract ICI's detrimental effects should be investigated. So far, conventional CV risk factors have not been able to identify at-risk patients of ICI-associated atherosclerosis. Identification of novel (proinflammatory) biomarkers which can distinguish at-risk populations could greatly improve the prospects of cancer survivors in the future but are probably hard to find due to confounding generation of tumor-related proinflammatory mediators. We would therefore highly recommend to go beyond classical risk assessment and implement non-traditional risk stratification parameters, especially (advanced) imaging strategies, such as intima-media thickness (IMT) or PWV, but also coronary CT, to assess aggravated atherosclerosis and identify at-risk patients.

To improve our knowledge on the scale and severity of ICI-associated atherosclerotic CVD, it is essential to increase awareness among all physicians that encounter either current receivers of ICI therapy or long-term cancer survivors. By actively monitoring these (ex-)patients, steps can be made towards a registry where data on the history, stadium, propensity score, course of treatment and IRAEs, and their pathophysiology can be collected. Moreover, meta-analyses of specific subgroups of patients, for example, those who previously underwent chemotherapy or radiation therapy, those with pre-existing CVD risk factors or those on CV medication, could aid in the risk-stratification of these patients. Additionally, long-term effects could become evident when patients are followed up for an extended time period and the efficiency of treatment options could be analyzed to optimize quality-of-life of these survivors. Until then, optimal risk assessment strategies and optimal clinical surveillance for CVD are paramount to reduce atherosclerotic CVD-associated mortality and morbidity in ICI-treated patients.

Author affiliations

¹Department of Medical Biochemistry, Amsterdam Cardiovascular Sciences (ACS), Amsterdam UMC, Location AMC, University of Amsterdam, Amsterdam, Netherlands

²Department of Psychosocial Research and Epidemiology (PSOE), Netherlands Cancer Institute, Amsterdam, Netherlands

³Department of Hematology, Amsterdam UMC, University of Amsterdam, Amsterdam, Cancer Center Amsterdam and LYMMCARE, Amsterdam, Netherlands

⁴Department of Cardiology, Heart Lung Centre, Leiden University Medical Centre, Leiden, Netherlands

⁵Institute for Cardiovascular Prevention (IPEK), Ludwig Maximilian's University, Munich, Germany

⁶German Centre for Cardiovascular Research (DZHK), Partner Site Munich Heart Alliance, Munich, Germany

⁷Department of Medical Oncology, Antoni van Leeuwenhoek - Netherlands Cancer Institute, Amsterdam, Netherlands

Contributors All authors contributed to the design and drafting of the manuscript.

Funding This study was funded by The Rebrandt Institute of Cardiovascular Science (Rembrandt Grant 2020); Cancer Center Amsterdam (CCA grant 2020).

Competing interests None declared.

Patient consent for publication Not required.

Provenance and peer review Not commissioned; externally peer reviewed.

Open access This is an open access article distributed in accordance with the Creative Commons Attribution Non Commercial (CC BY-NC 4.0) license, which permits others to distribute, remix, adapt, build upon this work non-commercially, and license their derivative works on different terms, provided the original work is properly cited, appropriate credit is given, any changes made indicated, and the use is non-commercial. See <http://creativecommons.org/licenses/by-nc/4.0/>.

REFERENCES

- Hodi FS, Chiarion-Sileni V, Gonzalez R, et al. Nivolumab plus ipilimumab or nivolumab alone versus ipilimumab alone in advanced melanoma (CheckMate 067): 4-year outcomes of a multicentre, randomised, phase 3 trial. *Lancet Oncol* 2018;19:1480–92.
- Larkin J, Chiarion-Sileni V, Gonzalez R, et al. Five-Year survival with combined nivolumab and ipilimumab in advanced melanoma. *N Engl J Med* 2019;381:1535–46.
- Postow MA, Sidlow R, Hellmann MD. Immune-Related adverse events associated with immune checkpoint blockade. *N Engl J Med* 2018;378:158–68.
- Haslam A, Prasad V. Estimation of the percentage of US patients with cancer who are eligible for and respond to checkpoint inhibitor immunotherapy drugs. *JAMA Netw Open* 2019;2:e192535.
- Herbst RS, Giaccone G, de Marinis F, et al. Atezolizumab for first-line treatment of PD-L1-Selected patients with NSCLC. *N Engl J Med* 2020;383:1328–39.
- Mittendorf EA, Zhang H, Barrios CH, et al. Neoadjuvant atezolizumab in combination with sequential nab-paclitaxel and anthracycline-based chemotherapy versus placebo and chemotherapy in patients with early-stage triple-negative breast cancer (IMpassion031): a randomised, double-blind, phase 3 trial. *Lancet* 2020;396:1090–100.
- Galsky MD, Arijia José Ángel Arranz, Bamias A, et al. Atezolizumab with or without chemotherapy in metastatic urothelial cancer (IMvigor130): a multicentre, randomised, placebo-controlled phase 3 trial. *Lancet* 2020;395:1547–57.
- Gutzmer R, Stroyakovskiy D, Gogas H, et al. Atezolizumab, vemurafenib, and cobimetinib as first-line treatment for unresectable advanced BRAF^{V600} mutation-positive melanoma (IMspire150): primary analysis of the randomised, double-blind, placebo-controlled, phase 3 trial. *Lancet* 2020;395:1835–44.
- Powles T, Park SH, Voog E, et al. Avelumab maintenance therapy for advanced or metastatic urothelial carcinoma. *N Engl J Med* 2020;383:1218–30.
- Baxi S, Yang A, Gennarelli RL, et al. Immune-related adverse events for anti-PD-1 and anti-PD-L1 drugs: systematic review and meta-analysis. *BMJ* 2018;360:k793.
- Shankar B, Zhang J, Naqash AR, et al. Multisystem immune-related adverse events associated with immune checkpoint inhibitors for treatment of non-small cell lung cancer. *JAMA Oncol* 2020;6:1952–6.
- Salem J-E, Manouchehri A, Moey M, et al. Cardiovascular toxicities associated with immune checkpoint inhibitors: an observational, retrospective, pharmacovigilance study. *Lancet Oncol* 2018;19:1579–89.
- Escudier M, Cautela J, Malissen N, et al. Clinical features, management, and outcomes of immune checkpoint Inhibitor-Related cardiotoxicity. *Circulation* 2017;136:2085–7.
- Wang DY, Salem J-E, Cohen JV, et al. Fatal toxic effects associated with immune checkpoint inhibitors: a systematic review and meta-analysis. *JAMA Oncol* 2018;4:1721–8.
- Lindquist M. VigiBase, the who global ICSR database system: basic facts. *Drug Inf J* 2008;42:409–19.
- Wei SC, Meijers WC, Axelrod ML, et al. A genetic mouse model recapitulates immune checkpoint inhibitor-associated myocarditis and supports a mechanism-based therapeutic intervention. *Cancer Discov* 2021;11:614–25.
- Patrinely JR, Young AC, Quach H, et al. Survivorship in immune therapy: Assessing toxicities, body composition and health-related quality of life among long-term survivors treated with antibodies to programmed death-1 receptor and its ligand. *Eur J Cancer* 2020;135:211–20.
- O'Reilly A, Hughes P, Mann J, et al. An immunotherapy survivor population: health-related quality of life and toxicity in patients with metastatic melanoma treated with immune checkpoint inhibitors. *Support Care Cancer* 2020;28:561–70.
- Coureau M, Meert A-P, Berghmans T, et al. Efficacy and toxicity of immune -Checkpoint inhibitors in patients with preexisting autoimmune disorders. *Front Med* 2020;7:137.
- Gremese E, Alivernini S, Ferraccioli ES, et al. Checkpoint inhibitors (CPI) and autoimmune chronic inflammatory diseases (ACIDs): tolerance and loss of tolerance in the occurrence of immunorheumatologic manifestations. *Clin Immunol* 2020;214:108395.
- Lutgens E, Seijkens TTP. Cancer patients receiving immune checkpoint inhibitor therapy are at an increased risk for atherosclerotic cardiovascular disease. *J Immunother Cancer* 2020;8:e000300.
- Johnson DB, Sullivan RJ, Ott PA, et al. Ipilimumab therapy in patients with advanced melanoma and preexisting autoimmune disorders. *JAMA Oncol* 2016;2:234–40.
- Menzies AM, Johnson DB, Ramanujam S, et al. Anti-Pd-1 therapy in patients with advanced melanoma and preexisting autoimmune disorders or major toxicity with ipilimumab. *Ann Oncol* 2017;28:368–76.
- Tison A, Quéré G, Misery L, et al. Safety and efficacy of immune checkpoint inhibitors in patients with cancer and preexisting autoimmune disease: a nationwide, multicenter cohort study. *Arthritis Rheumatol* 2019;71:2100–11.
- Seijkens TTP, Lutgens E. Cardiovascular oncology: exploring the effects of targeted cancer therapies on atherosclerosis. *Curr Opin Lipidol* 2018;29:381–8.
- Cuddy S, Payne DL, Murphy DJ, et al. Incidental coronary artery calcification in cancer imaging. *JACC CardioOncol* 2019;1:135–7.
- Vincent L, Leedy D, Masri SC, et al. Cardiovascular disease and cancer: is there increasing overlap? *Curr Oncol Rep* 2019;21:47.
- Tomita Y, Sueta D, Kakiuchi Y, et al. Acute coronary syndrome as a possible immune-related adverse event in a lung cancer patient achieving a complete response to anti-PD-1 immune checkpoint antibody. *Ann Oncol* 2017;28:2893–5.
- Hu Y-B, Zhang Q, Li H-J, et al. Evaluation of rare but severe immune related adverse effects in PD-1 and PD-L1 inhibitors in non-small cell lung cancer: a meta-analysis. *Transl Lung Cancer Res* 2017;6:S8–20.
- Bar J, Markel G, Gottfried T, et al. Acute vascular events as a possibly related adverse event of immunotherapy: a single-institute retrospective study. *Eur J Cancer* 2019;120:122–31.
- Drobni ZD, Alvi RM, Taron J, et al. Association between immune checkpoint inhibitors with cardiovascular events and atherosclerotic plaque. *Circulation* 2020;142:2299–311.
- Kusters PJH, Lutgens E, Seijkens TTP. Exploring immune checkpoints as potential therapeutic targets in atherosclerosis. *Cardiovasc Res* 2018;114:368–77.
- Solinas C, Saba L, Sganzerla P, et al. Venous and arterial thromboembolic events with immune checkpoint inhibitors: a systematic review. *Thromb Res* 2020;196:444–53.
- Abdol Razak NB, Jones G, Bhandari M, et al. Cancer-Associated thrombosis: an overview of mechanisms, risk factors, and treatment. *Cancers* 2018;10. doi:10.3390/cancers10100380. [Epub ahead of print: 11 10 2018].
- Tarkin JM, Joshi FR, Rudd JHF. PET imaging of inflammation in atherosclerosis. *Nat Rev Cardiol* 2014;11:443–57.
- Poels K, van Leent MMT, Boutros C, et al. Immune checkpoint inhibitor therapy aggravates T Cell-Driven plaque inflammation in atherosclerosis. *JACC CardioOncol* 2020;2:599–610.
- Calabretta R, Hoeller C, Pichler V, et al. Immune checkpoint inhibitor therapy induces inflammatory activity in large arteries. *Circulation* 2020;142:2396–8.
- Jonasson L, Holm J, Skalli O, et al. Regional accumulations of T cells, macrophages, and smooth muscle cells in the human atherosclerotic plaque. *Arteriosclerosis* 1986;6:131–8.
- Rohm I, Atiskova Y, Drobni S, et al. Decreased regulatory T cells in vulnerable atherosclerotic lesions: imbalance between pro- and anti-inflammatory cells in atherosclerosis. *Mediators Inflamm* 2015;2015:1–13.
- Lamberti G, Gelsomino F, Brocchi S, et al. New disappearance of complicated atheromatous plaques on rechallenge with PD-1/PD-L1 axis blockade in non-small cell lung cancer patient: follow up of an unexpected event. *Ther Adv Med Oncol* 2020;12:1758835920913801.
- Gelsomino F, Fiorentino M, Zompatori M, et al. Programmed death-1 inhibition and atherosclerosis: can nivolumab vanish complicated atheromatous plaques? *Ann Oncol* 2018;29:284–6.
- Puri R, Nissen SE, Libby P, et al. C-Reactive protein, but not low-density lipoprotein cholesterol levels, associate with coronary

- atheroma regression and cardiovascular events after maximally intensive statin therapy. *Circulation* 2013;128:2395–403.
- 43 van der Valk FM, Kuijk C, Verweij SL, et al. Increased haematopoietic activity in patients with atherosclerosis. *Eur Heart J* 2017;38:425–32.
 - 44 Fernandez DM, Rahman AH, Fernandez NF, et al. Single-Cell immune landscape of human atherosclerotic plaques. *Nat Med* 2019;25:1576–88.
 - 45 Depuydt MAC, Prange KHM, Slenders L, et al. Microanatomy of the human atherosclerotic plaque by single-cell transcriptomics. *Circ Res* 2020;127:1437–55.
 - 46 Winkels H, Ehinger E, Vassallo M, et al. Atlas of the immune cell repertoire in mouse atherosclerosis defined by single-cell RNA-sequencing and mass cytometry. *Circ Res* 2018;122:1675–88.
 - 47 Padgett LE, Araujo DJ, Hedrick CC, et al. Functional crosstalk between T cells and monocytes in cancer and atherosclerosis. *J Leukoc Biol* 2020;108:297–308.
 - 48 Gotsman I, Grabie N, Dacosta R, et al. Proatherogenic immune responses are regulated by the PD-1/PD-L pathway in mice. *J Clin Invest* 2007;117:2974–82.
 - 49 Bu D-xiu, Tarrio M, Maganto-Garcia E, et al. Impairment of the programmed cell death-1 pathway increases atherosclerotic lesion development and inflammation. *Arterioscler Thromb Vasc Biol* 2011;31:1100–7.
 - 50 Buono C, Pang H, Uchida Y, et al. B7-1/B7-2 costimulation regulates plaque antigen-specific T-cell responses and atherogenesis in low-density lipoprotein receptor-deficient mice. *Circulation* 2004;109:2009–15.
 - 51 Ewing MM, Karper JC, Abdul S, et al. T-Cell co-stimulation by CD28-CD80/86 and its negative regulator CTLA-4 strongly influence accelerated atherosclerosis development. *Int J Cardiol* 2013;168:1965–74.
 - 52 Matsumoto T, Sasaki N, Yamashita T, et al. Overexpression of cytotoxic T-Lymphocyte-Associated antigen-4 prevents atherosclerosis in mice. *Arterioscler Thromb Vasc Biol* 2016;36:1141–51.
 - 53 Poels K, van Leent MMT, Reiche ME, et al. Antibody-Mediated inhibition of CTLA4 aggravates atherosclerotic plaque inflammation and progression in hyperlipidemic mice. *Cells* 2020;9. doi:10.3390/cells9091987. [Epub ahead of print: 29 08 2020].
 - 54 Newman JL, Stone JR. Immune checkpoint inhibition alters the inflammatory cell composition of human coronary artery atherosclerosis. *Cardiovasc Pathol* 2019;43:107148.
 - 55 Luoma AM, Suo S, Williams HL, et al. Molecular pathways of colon inflammation induced by cancer immunotherapy. *Cell* 2020;182:655–71.
 - 56 Schiffer WB, Deych E, Lenihan DJ, et al. Coronary and aortic calcification are associated with cardiovascular events on immune checkpoint inhibitor therapy. *Int J Cardiol* 2021;322:177–82.
 - 57 Lorenz MW, Markus HS, Bots ML, et al. Prediction of clinical cardiovascular events with carotid intima-media thickness: a systematic review and meta-analysis. *Circulation* 2007;115:459–67.
 - 58 Vlachopoulos C, Aznaouridis K, Stefanadis C. Prediction of cardiovascular events and all-cause mortality with arterial stiffness: a systematic review and meta-analysis. *J Am Coll Cardiol* 2010;55:1318–27.
 - 59 Ben-Shlomo Y, Spears M, Boustred C, et al. Aortic pulse wave velocity improves cardiovascular event prediction: an individual participant meta-analysis of prospective observational data from 17,635 subjects. *J Am Coll Cardiol* 2014;63:636–46.
 - 60 Kwon O, Kang S-J, Kang SH, et al. Relationship between serum inflammatory marker levels and the dynamic changes in coronary plaque characteristics after statin therapy. *Circ Cardiovasc Imaging* 2017;10.
 - 61 Antonopoulos AS, Margaritis M, Lee R, et al. Statins as anti-inflammatory agents in atherogenesis: molecular mechanisms and lessons from the recent clinical trials. *Curr Pharm Des* 2012;18:1519–30.
 - 62 Nidorf SM, Fiolet ATL, Mosterd A, et al. Colchicine in patients with chronic coronary disease. *N Engl J Med* 2020;383:1838–47.
 - 63 Tardif J-C, Kouz S, Waters DD, et al. Efficacy and safety of low-dose colchicine after myocardial infarction. *N Engl J Med* 2019;381:2497–505.
 - 64 Kim ST, Bittar M, Kim HJ, et al. Recurrent pseudogout after therapy with immune checkpoint inhibitors: a case report with immunoprofiling of synovial fluid at each flare. *J Immunother Cancer* 2019;7:126.
 - 65 Cortellini A, Tucci M, Adamo V, et al. Integrated analysis of concomitant medications and oncological outcomes from PD-1/PD-L1 checkpoint inhibitors in clinical practice. *J Immunother Cancer* 2020;8:e001361.
 - 66 De Giorgi V, Grazzini M, Benemei S, et al. Propranolol for off-label treatment of patients with melanoma: results from a cohort study. *JAMA Oncol* 2018;4:e172908.
 - 67 Kokolus KM, Zhang Y, Sivik JM, et al. Beta blocker use correlates with better overall survival in metastatic melanoma patients and improves the efficacy of immunotherapies in mice. *Oncimmunology* 2018;7:e1405205.
 - 68 Liu X, Bao X, Hu M, et al. Inhibition of PCSK9 potentiates immune checkpoint therapy for cancer. *Nature* 2020;588:693–8.
 - 69 Xia Y, Xie Y, Yu Z, et al. The mevalonate pathway is a druggable target for vaccine adjuvant discovery. *Cell* 2018;175:1059–73.
 - 70 Yang W, Bai Y, Xiong Y, et al. Potentiating the antitumour response of CD8⁽⁺⁾ T cells by modulating cholesterol metabolism. *Nature* 2016;531:651–5.
 - 71 Ma X, Bi E, Lu Y, et al. Cholesterol Induces CD8⁺ T Cell Exhaustion in the Tumor Microenvironment. *Cell Metab* 2019;30:143–56.