

CASE REPORT

Open Access



# Increased FDG avidity in lymphoid tissue associated with response to combined immune checkpoint blockade

Katy K. Tsai<sup>1\*</sup>, Miguel H. Pampaloni<sup>2</sup>, Charity Hope<sup>3</sup>, Alain P. Algazi<sup>1</sup>, Britt-Marie Ljung<sup>4</sup>, Laura Pincus<sup>3</sup> and Adil I. Daud<sup>1</sup>

## Abstract

**Background:** Antibodies against programmed death 1 (PD-1) receptor and cytotoxic T-lymphocyte-associated antigen 4 (CTLA-4) have transformed the systemic treatment of melanoma and many other cancers. Understanding the spectrum of benign findings and atypical response patterns seen in immune checkpoint blockade is important for accurately assessing treatment response as these immunotherapies become more widely used.

**Case presentation:** We report a 63-year-old man with metastatic melanoma successfully treated with combination CTLA-4 and PD-1 blockade (ipilimumab and nivolumab), after non-response to pembrolizumab monotherapy. The initial impression of disease progression, based on cutaneous and PET/CT findings of increased fluoro-2-deoxy-D-glucose (FDG) uptake in benign lymphoid tissue, proved to be erroneous after assiduous review of radiographic imaging and correlative pathology.

**Conclusions:** These findings indicate that increased FDG uptake in benign lymphoid tissue seen on PET/CT may be a surrogate marker of immune activation and treatment response. Prospective studies will be invaluable in validating immune-related radiographic findings as a prognostic biomarker of response in cancer patients being treated with immune checkpoint blockade.

**Keywords:** Immunotherapy, Biomarker, PD-1, CTLA-4, PET/CT

**Abbreviations:** CT, Computed tomography; CTLA-4, Cytotoxic T-lymphocyte-associated antigen 4; FDG, Fluoro-2-deoxy-D-glucose; irRC, Immune related response criteria; PD-1, Programmed death receptor-1; PET, Positron emission tomography; RECIST, Response evaluation criteria in solid tumors; SLNB, Sentinel lymph node biopsy; SUV, Standardized uptake value; WLE, Wide local excision

## Background

Melanoma is an aggressive cutaneous neoplasm. Surgical resection for early stage melanoma is often curative, but metastatic disease carries a poor prognosis, highlighting the importance of accurate staging. Whole-body positron emission tomography (PET) with 2-[fluorine-18]-fluoro-2-deoxy-D-glucose (FDG) combined with computed tomography (CT) scans demonstrate improved sensitivity and specificity for melanoma detection, and their utility in melanoma staging and monitoring is well established [1–5]. As systemic treatments for melanoma have

advanced, there has been increasing interest in using FDG avidity not only for staging and monitoring, but as a predictive biomarker to assess prognosis and effectiveness of therapy [6].

We present a case of increased FDG uptake in lymphoid tissue as a surrogate marker of immune activation in a patient with metastatic melanoma treated with combination ipilimumab and nivolumab, following non-response to pembrolizumab monotherapy. Our discussion includes details of radiographic imaging and pathologic analyses.

## Case presentation

A 63-year-old man came to the University of California, San Francisco in May 2015 seeking care for his

\* Correspondence: [katy.tsai@ucsf.edu](mailto:katy.tsai@ucsf.edu)

<sup>1</sup>Helen Diller Family Comprehensive Cancer Center, University of California, San Francisco, 1600 Divisadero Street, Box 1770, San Francisco, CA 94115, USA  
Full list of author information is available at the end of the article



melanoma. Review of outside medical records revealed that in August 2014, a biopsy of a left scalp lesion showed a non-ulcerated, 1.3 mm thick melanoma. He subsequently underwent wide local excision (WLE) and sentinel lymph node biopsy (SLNB). The SLNB was positive for a 4 mm focus of BRAF wild-type melanoma in the subcapsular region of a left cervical lymph node. A PET/CT scan did not show any metastatic lesions.

During his consultation at UCSF, the initial diagnosis of stage IIIA melanoma was confirmed. Unfortunately, in the interim he had developed new hyperpigmented papules on his left chest. One was biopsied on 5/19/15, and pathology demonstrated features of epidermotropic metastatic melanoma. He was upstaged to stage IV melanoma, and on 7/1/15 was started on a clinical trial of intralesional IL-12. He had progressive lesions after 12 weeks on therapy, and on 9/15/15 was transitioned to standard of care pembrolizumab. He received two doses (10/5/15, 10/26/15) which were well tolerated, but had rapidly increasing size and number of hyperpigmented papules and plaques across his chest, bilateral arms and back. On 11/16/15 he received his first dose of combination ipilimumab/nivolumab. A PET/CT scan on 11/20/15 did not show any lesions concerning for metastasis. He went on to receive four induction doses of ipilimumab/nivolumab; a PET/CT scan was repeated on 2/11/16 and he was transitioned to nivolumab monotherapy. At this time, the patient remains on nivolumab and is tolerating treatment well.

## Methods

### Radiologic technique

Patient's fasting time was at least six hours. Following intravenous administration of F18-FDG, CT was acquired from vertex to toes with intravenous contrast (Omnipaque 350), followed by an emission PET scan. A rotating 3D maximum intensity projection image, as well as axial, coronal, and sagittal PET images were interpreted.

### Diagnostic dermatopathology

Punch biopsies of cutaneous chest lesions were obtained prior to and during immunotherapy. Immunohistochemical staining was performed with antibodies against Melan-A (clone A103; dilution 1:200) (Dako, Carpinteria, CA).

### Diagnostic fine needle aspiration

Inguinal lymph nodes were visualized with ultrasound imaging. Targets were oriented in a position that allowed sampling throughout the hypoechoic cortex. On-site smear evaluation showed adequate material.

## Results

### Clinical findings

The patient had widespread cutaneous metastases that were readily clinically observed though not detected on PET/CT. His photograph on 10/5/15, prior to pembrolizumab, shows hyperpigmented papules scattered on the chest and neck (Fig. 1a). While receiving pembrolizumab, he developed increasing confluence of existing chest papules, and numerous new hyperpigmented papules on the neck, abdomen and bilateral upper arms. His treatment was changed to ipilimumab/nivolumab on 11/16/15 due to clinical concern for progressive disease. Upon completion of ipilimumab/nivolumab induction, clinical photographs were repeated on 2/23/16 (Fig. 1b). Although his appearance continued to be concerning for progression, there were subtle improvements (absence of new lesions, flattening papules) towards the end of the induction period.

### Radiologic findings

The PET/CT on 11/20/15, four days after the first dose of ipilimumab/nivolumab, showed no remarkable areas of FDG avidity (Fig. 2a). The PET/CT on 2/11/16 showed hypermetabolic lymph nodes throughout multiple nodal stations: in bilateral inguinal, iliac, and axillary lymph



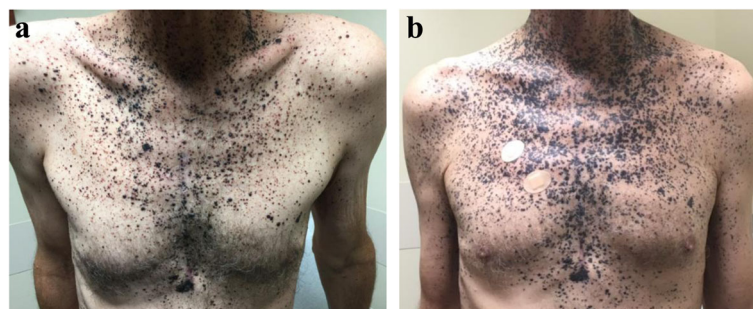

**Fig. 1** Clinical photographs prior to and during treatment with immune checkpoint inhibition. Panel **a** shows a photograph of the chest from 10/5/15 prior to initiation of pembrolizumab, with numerous hyperpigmented papules and plaques scattered across the chest. Panel **b** shows a photograph of the chest from 2/23/16, after completing ipilimumab/nivolumab induction. There is increased confluence of existing lesions, as well as new hyperpigmented papules on the bilateral upper arms and the neck



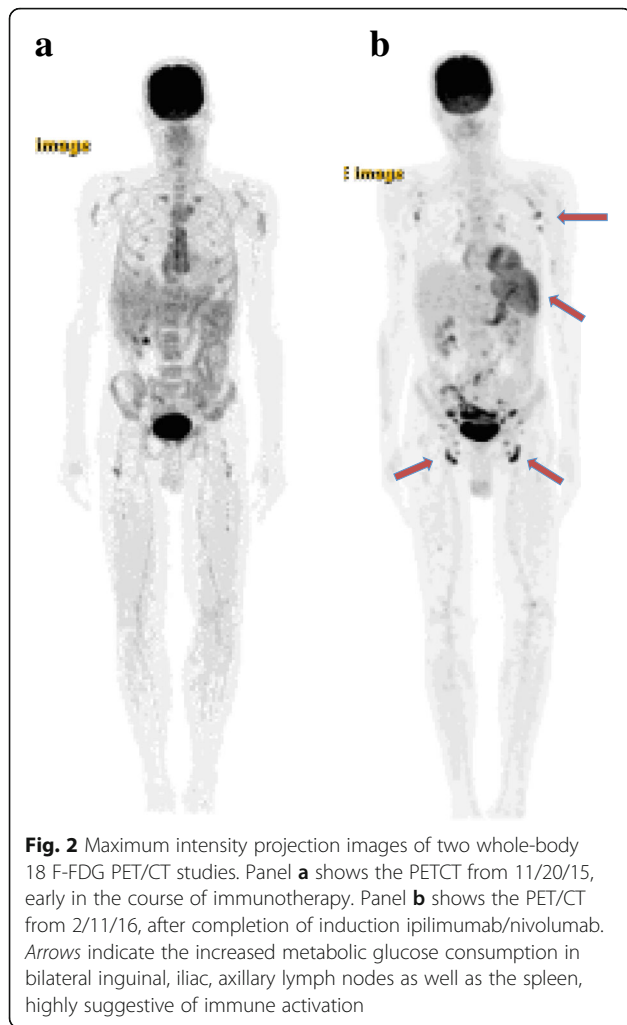

nodes as well as in the spleen (Fig. 2b). The inguinal lymph nodes were the largest, measuring 8 mm in short axis, and with increased FDG avidity (12 SUV<sub>max</sub>). There was initial concern for progressive disease, however the bilateral pattern of uptake, preservation of fatty hilum, and concurrent splenic hypermetabolism (8.4 SUV<sub>max</sub>) combined with clinically slowed growth and flattening of cutaneous lesions were suggestive of FDG avidity as a marker of immune activation rather than progressive disease.

#### Pathologic findings

The skin biopsy on 5/19/15, prior to pembrolizumab therapy, revealed a narrow diameter compound proliferation of melanocytes (Fig. 3a). There were nests of melanocytes within the lower epidermis and scattered single melanocytes in irregular pagetoid array above the basal layer of the epidermis. There were similar melanocytes in the dermis, and mitotic figures were evident among

the dermal melanocytes (Fig. 3b). The melanocytes in the dermis generally did not diminish in size with descent. These findings were consistent with epidermotropic metastatic melanoma.

A punch biopsy was obtained of cutaneous lesions on the right chest on 2/18/16, which showed melanophages and fibrosis. A Melan-A immunostain confirmed that no melanocytes were present in the dermis. These features were consistent with complete regression of melanoma (Fig. 3c, d).

Fine needle aspiration of bilateral inguinal lymph nodes was done on 2/17/16. Pathology yielded unremarkable small lymphocytes, without evidence of malignancy [7, 8] (Fig. 3e).

#### Conclusions

Monoclonal antibodies against PD-1 and CTLA-4 are approved for advanced melanoma, non-small cell lung cancer, and renal cell carcinoma, and are being investigated in numerous other cancers. Use of immunotherapies is poised to increase in the coming years, thus highlighting the need for clinicians to gain expertise in immunotherapeutic response patterns.

Historically, the Response Evaluation Criteria in Solid Tumors (RECIST) have been the most widely accepted guidelines for defining solid tumor progression [9, 10]. However, atypical response patterns have been demonstrated in clinical trials of ipilimumab [11] and pembrolizumab [12], and have led to the development of immune-related response criteria (irRC) [11]. Described patterns of atypical response, or pseudoprogression, have included initial increases in the size of target lesions followed by decreases without the appearance of new lesions, and regression of target lesions but with appearance of new lesions. Benign lymphadenopathy has also been described as a radiographic finding in melanoma patients treated with anti-CTLA-4 therapy, the most common pattern reported to be sarcoid-like and in a bilateral hilar and mediastinal distribution. These findings were seen in a series of eight patients on anti-CTLA-4 therapy; there was no reported detail on FDG avidity. Interestingly, in the same series, radiologic evidence of immune-related effects seemed to correlate with response to treatment [13]. More recent efforts to identify an imaging biomarker have reported an elevated spleen-to-liver SUV ratio to be associated with increased overall survival in metastatic melanoma patients treated with anti-CTLA-4 or anti-PD-1 therapy [14].

Our case is the first report of FDG-avid diffuse lymphadenopathy occurring with combined CTLA-4 and PD-1 blockade, with correlative pathology confirming benign lymphadenopathy and regression of



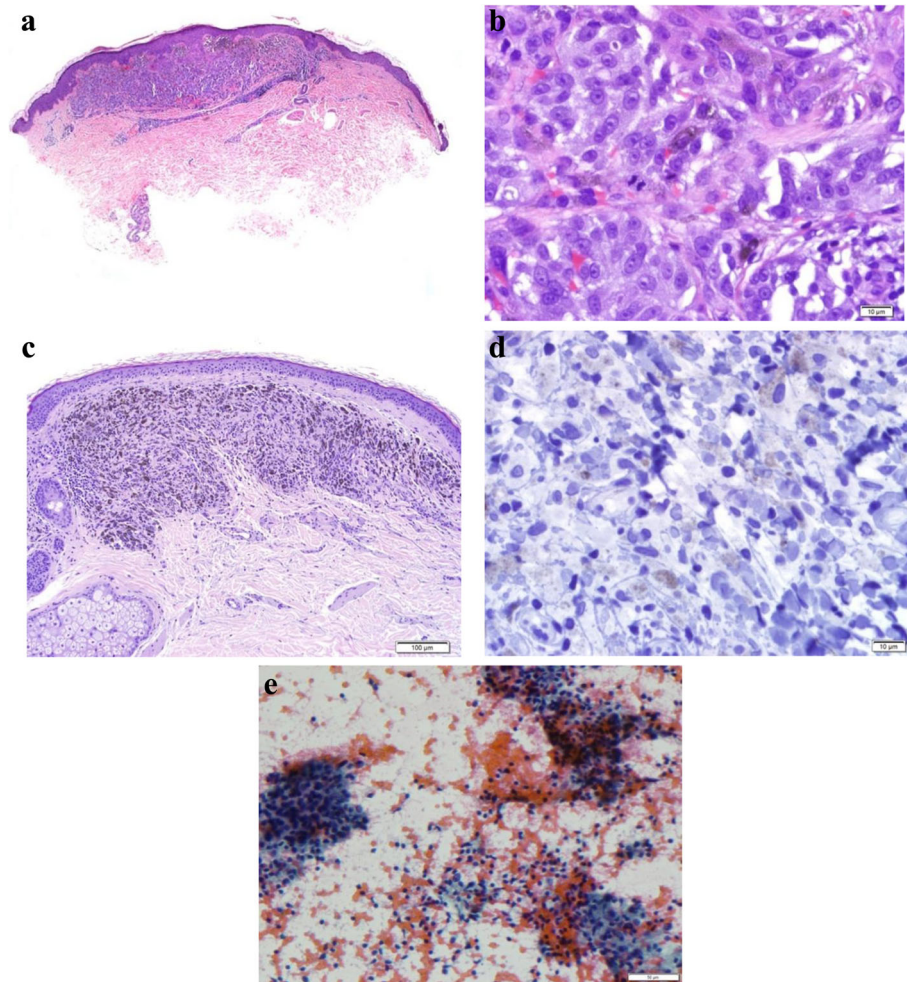

**Fig. 3** Punch biopsies of cutaneous lesions of the chest before (Panels **a** and **b**) and during (Panels **c** and **d**) systemic immunotherapy. Panel **a** shows a narrow-based compound melanocytic proliferation at low power (4x) with a few nests of melanocytes within the lower epidermis and a few melanocytes above the basal layer of the epidermis. In addition, there are nests of melanocytes within the dermis and mitotic figures are present among them. These features are consistent with metastatic melanoma. Panel **b** shows a high-power view (60x) of the melanocytes in the dermis, highlighting scattered dermal mitoses. Panel **c** shows a biopsy on treatment at low power (10x) with an area of complete regression of metastatic melanoma with dermal fibrosis and numerous melanophages. A high-power view (60x) of a Melan-A immunoperoxidase stain, shown in Panel **d**, does not show any labeling, confirming that there is no evidence of residual melanoma. Panel **e** shows the cytology smear from the inguinal node fine needle aspiration at 200x, with predominantly small unremarkable lymphocytes

cutaneous metastases. The initial clinical impression of disease progression proved to be erroneous after assiduous review of radiographic imaging and biopsy results. This highlights the importance of multi-disciplinary evaluation of these cases, and the need for more prospective work to evaluate FDG avidity of benign lymphoid tissue in a larger case series as a surrogate for clinical benefit [15]. Heightened awareness of the full spectrum of benign findings and atypical response patterns seen with immunotherapies will improve our care of cancer patients being treated with these increasingly widespread agents, and encourage further research and development of novel imaging biomarkers.

#### Acknowledgements

Not applicable.

#### Funding

No external funding was used for the design and conduct of this report; collection, management, analysis and interpretation of data; and preparation, review and approval of this manuscript.

#### Availability of data and material

Data sharing not applicable to this article as no datasets were generated or analyzed during the current study.

#### Authors' contributions

KKT conceptualized and designed this report, analyzed and interpreted patient data, and drafted the manuscript. AID made substantial contributions to the conceptualization and design of this report, and analyzed and interpreted patient data. MHP made substantial contributions to acquisition, analysis and interpretation of radiologic data. BML, LP and CH made

substantial contributions to the acquisition, analysis and interpretation of dermatopathologic and cytopathologic data. APA made substantial contributions to the analysis and interpretation of patient data. All authors read the draft, critically revised the draft for intellectual content, and approved the final manuscript.

#### Competing interests

KKT, MHP, CH, LP, BML have no potential conflicts of interest to report. APA reports research funding from Merck, Bristol-Myers Squibb, AstraZeneca, MedImmune, Oncosec, Novartis, and GlaxoSmithKline. AID is the recipient of grants from Bristol-Myers Squibb, Genentech, Merck, and Roche, as well as consulting fees/honoraria from Merck, and Roche.

#### Consent for publication

Written informed consent for publication of clinical details and/or clinical images was obtained from the patient. A copy of the consent form is available for review by the Editor of this journal.

#### Ethics approval and consent to participate

Not applicable.

#### Author details

<sup>1</sup>Helen Diller Family Comprehensive Cancer Center, University of California, San Francisco, 1600 Divisadero Street, Box 1770, San Francisco, CA 94115, USA.

<sup>2</sup>Department of Radiology and Biomedical Imaging, University of California, San Francisco, 505 Parnassus Avenue, San Francisco, CA 94117, USA. <sup>3</sup>Department of Dermatology, University of California, San Francisco, 1701 Divisadero Street, San Francisco, CA 94115, USA. <sup>4</sup>Department of Pathology, University of California, San Francisco, 1600 Divisadero Street, San Francisco, CA 94115, USA.

Received: 15 July 2016 Accepted: 31 August 2016

Published online: 20 September 2016

#### References

- Gritters LS, Francis IR, Zasadny KR, Wahl RL. Initial assessment of positron emission tomography using 2-Fluorine-18-Fluoro-2-Deoxy-D-glucose in the imaging of malignant melanoma. *J Nucl Med.* 1993;34(9):1420–7.
- Gillies RJ, Robey I, Gatenby RA. Causes and consequences of increased glucose metabolism of cancers. *J Nucl Med.* 2008;49 Suppl 2:245–425.
- Mottaghy FM, Sunderkötter C, Schubert R, Wohlfart P, Blumstein NM, Neumaier B, et al. Direct comparison of [18 F]FDG PET/CT with PET alone and with side-by-side PET and CT in patients with malignant melanoma. *Eur J Nucl Med Mol Imaging.* 2007;34(9):1355–64.
- Swetter SM, Carroll LA, Johnson DL, Segall GM. Positron emission tomography is superior to computed tomography for metastatic detection in melanoma patients. *Ann Surg Oncol.* 2002;9(7):646–53.
- Rinne D, Baum RP, Hör G, Kaufmann R. Primary staging and follow-up of high risk melanoma patients with whole-body 18 F-fluorodeoxyglucose positron emission tomography. *Cancer.* 1998;82(9):1664–71.
- Perng P, Marcus C, Subramaniam RM. 18 F-FDG PET/CT and Melanoma: staging, immune modulation and mutation-targeted therapy assessment, and prognosis. *Am J Roentgenol.* 2015;205(2):259–70.
- Rodrigues LKE, Leong SPL, Ljung B-M, Sagebiel RW, Burnside N, Hu TW, et al. Fine needle aspiration in the diagnosis of metastatic melanoma. *J Am Acad Dermatol.* 2000;42(5, Part 1):735–40.
- Hall BJ, Schmidt RL, Sharma RR, Layfield LJ. Fine-needle aspiration cytology for the diagnosis of metastatic melanoma. *Am J Clin Pathol.* 2013;140(5): 635–42.
- Therasse P, Arbuck SG, Eisenhauer EA, Wanders J, Kaplan RS, Rubinstein L, et al. New guidelines to evaluate the response to treatment in solid tumors. *J Natl Cancer Inst.* 2000;92(3):205–16.
- Eisenhauer EA, Therasse P, Bogaerts J, Schwartz LH, Sargent D, Ford R, et al. New response evaluation criteria in solid tumours: Revised RECIST guideline (version 1.1). *Eur J Cancer.* 2009;45(2):228–47.
- Wolchok JD, Hoos A, O'Day S, Weber JS, Hamid O, Lebbé C, et al. Guidelines for the evaluation of immune therapy activity in solid tumors: immune-related response criteria. *Clin Cancer Res.* 2009;15(23):7412–20.
- Hodi FS, Hwu W-J, Kefford R, Weber JS, Daud A, Hamid O, et al. Evaluation of Immune-Related Response Criteria and RECIST v1.1 in Patients With Advanced Melanoma Treated With Pembrolizumab. *J Clin Oncol.* 2016; 34(13):1510–7.
- Bronstein Y, Ng CS, Hwu P, Hwu W-J. Radiologic manifestations of immune-related adverse events in patients with metastatic melanoma undergoing anti-ctla-4 antibody therapy. *Am J Roentgenol.* 2011;197(6): W992–1000.
- Wong ANM, Callahan J, Beresford J, Herschtal A, Fullerton S, Milne D, et al. Spleen to liver ratio (SLR): Novel PET imaging biomarker for prediction of overall survival after ipilimumab and anti-PD1 in patients with metastatic melanoma. *J Clin Oncol [Internet].* [cited 2016 Jul 1]; Available from: <http://meetinglibrary.asco.org/content/163854-176>.
- Chiou VL, Burotto M. Pseudoprogression and Immune-Related Response in Solid Tumors. *J Clin Oncol.* 2015 Aug 10;JCO.2015.61.6870.

Submit your next manuscript to BioMed Central and we will help you at every step:

- We accept pre-submission inquiries
- Our selector tool helps you to find the most relevant journal
- We provide round the clock customer support
- Convenient online submission
- Thorough peer review
- Inclusion in PubMed and all major indexing services
- Maximum visibility for your research

Submit your manuscript at  
[www.biomedcentral.com/submit](http://www.biomedcentral.com/submit)

